Use of radioactive seed localization to guide removal of a non-palpable endometriotic lesion: a case report

Lara Quintas MD , Sergi Vidal-Sicart MD PhD , Rafael Salvador MD , Camil Castelo-Branco MD PhD , Adela Saco MD , Francisco Carmona MD PhD

PII: \$1553-4650(19)31265-8

DOI: https://doi.org/10.1016/j.jmig.2019.10.013

Reference: JMIG 3985

To appear in: The Journal of Minimally Invasive Gynecology

Received date: 12 August 2019 Revised date: 2 October 2019 Accepted date: 17 October 2019



Please cite this article as: Lara Quintas MD, Sergi Vidal-Sicart MD PhD, Rafael Salvador MD, Camil Castelo-Branco MD PhD, Adela Saco MD, Francisco Carmona MD PhD, Use of radioactive seed localization to guide removal of a non-palpable endometriotic lesion: a case report, *The Journal of Minimally Invasive Gynecology* (2019), doi: https://doi.org/10.1016/j.jmig.2019.10.013

This is a PDF file of an article that has undergone enhancements after acceptance, such as the addition of a cover page and metadata, and formatting for readability, but it is not yet the definitive version of record. This version will undergo additional copyediting, typesetting and review before it is published in its final form, but we are providing this version to give early visibility of the article. Please note that, during the production process, errors may be discovered which could affect the content, and all legal disclaimers that apply to the journal pertain.

© 2019 Published by Elsevier Inc. on behalf of AAGL.

Case Report

Use of radioactive seed localization to guide removal of a non-palpable

endometriotic lesion: a case report

Lara Quintas MD ¹, Sergi Vidal-Sicart MD PhD ², Rafael Salvador MD ³, Camil

Castelo-Branco MD PhD 1, Adela Saco MD 4, Francisco Carmona MD PhD 1

¹ Department of Gynecology, Clinical Institute of Gynecology, Obstetrics, and

Neonatology, Hospital Clinic of Barcelona, Faculty of Medicine, University of

Barcelona, Institut d'Investigacions Biomédiques August Pi i Sunyer (IDIBAPS),

Barcelona, Spain.

² Department of Nuclear Medicine, Image Diagnostic Center, Hospital Clínic, University

of Barcelona, Barcelona, Spain..

Downloaded for Anonymous User (n/a) at Dokuz Eylül University For personal use only. No other uses without permission.

³ Department of Radiology, CDIC, Hospital Clinic, University of Barcelona, Barcelona,

Spain

⁴ Department of Pathology, Hospital Clinic, University of Barcelona, Barcelona, Spain.

Corresponding author: Dr. Francisco Carmona

Postal address: Hospital Clínic of Barcelona. Department of Gynecology. Villarroel,

170, 08036 Barcelona, Spain.

Phone number: 0034 932275436 (work). Fax number: 0034 932279325.

Email: fcarmona@clinic.cat

Conflict of interest statement: The authors declare that they have no conflict of

interest and nothing to disclose.

1

Institutional Review Board/ Ethics committee approval was not necessary for this case.

Written informed consent was obtained from the patient.

Precis

Radioactive seed localization was used for the first time, to our knowledge, to localize

and excise a non-palpable extrapelvic endometriotic lesion.

Abstract

Extrapelvic endometriosis is a rare and usually misdiagnosed entity. Some extrapelvic

endometriotic lesions are small and non-palpable, which makes them difficult to locate

and remove. Here we report the use of radioactive seed localization (RSL) to locate

and guide the excision of a small, non-palpable endometriotic lesion. A 32-year old

woman presented with disabling pain in the right inguinal area. Magnetic resonance

Downloaded for Anonymous User (n/a) at Dokuz Eylül University For personal use only. No other uses without permission. Imaging and abdominal ultrasound results showed an 11-mm nodule in the abdominal

wall, in the vicinity of the groin, consistent with an endometriotic lesion. The radioactive

seed was placed within the lesion with the help of ultrasonography, and excision was

guided with a portable gamma camera. Complete excision of the endometriotic nodule

was achieved. We propose RSL as an accurate and feasible technique for the

treatment of non-palpable endometriotic lesions.

Keywords: radioactive seed localization, non-palpable extrapelvic lesions,

endometriosis, abdominal endometriosis.

Introduction

Endometriotic lesions typically occur in the pelvic area, i.e.: ovaries, vagina,

retrocervical space, rectosigmoid colon, bladder and round ligaments; however,

endometriotic tissue can also grow outside the pelvic cavity, including the abdominal

wall and the inguinal area [1]. These extrapelvic lesions are rare and often difficult to

diagnose [1].

2

Complete removal of lesions is the recommended treatment to relieve extrapelvic endometriosis symptoms [1]. Accurate lesion localization is essential for optimal surgical procedure, and small, non-palpable lesions are challenging to the surgeon. In the recent years, several methods have been developed to localize and guide excision of non-palpable lesions during surgery, mainly in the context of breast surgery [2]. Among them, radioactive seed localization (RSL) has proved to be an effective and safe procedure in the removal of non-palpable breast lesions [2,3]. Here we present a case of extrapelvic endometriosis where RSL was applied for the first time, as we haven't found it described on the literature, to remove a non-palpable endometriotic lesion in the inguinal area.

Case report

In 2018, a 32-year-old nulliparous woman presented with 3-years history of disabling of pain in the right iliac fossa and right inguinal area. According to a visual analog scale for pain, the severity of dysmenorrhea was 10/10. She had no complaints of dyspareunia, dyschezia or dysuria. In 2015, previous magnetic resonance imaging (MRI) identified a suspected endometriotic nodule in the right suprapubic abdominal wall that measured 2 x 2 x 1.2 cm. The patient had been in continuing therapy with oral contraceptives during the previous year. Continuous contraceptive treatment substantially reduced her pain in the right inguinal area, but she reported pain recurrence when the treatment was interrupted.

Physical examination identified no palpable lesions and confirmed pain close to the right inguinal ligament. MRI revealed a nodule of 11 mm in the right suprapubic abdominal wall, between the insertion of the abdominal oblique and anterior rectus abdominis muscles, adjacent to the groin (Figure 1). An abdominal ultrasound with assessment of the contralateral groin revealed a poorly-defined hypoechoic nodule of 12 mm related to the MRI results, consistent with an endometriotic lesion in the

abdominal wall in the inguinal area (Figure 2). No signs of deep endometriosis or ovarian endometriomas were found in the MRI or vaginal ultrasound exploration.

Patient asked for surgical treatment, as she desired to conceive in the near future and was scared of pain recurrence once treatment with oral contraception would be stopped. The case was presented to the hospital Endometriosis Committee, where, due to the localization and small size of the lesion together with the impossibility of contraceptive continuation, the treatment approach decided was surgery with previous localization of the lesion using RSL.

RSL was carried out using a titanium seed containing 7.4 MBq of lodine-125 (I-125).

This radionuclide has a half-life of approximately 60 days and is a 27 keV source of gamma radiation. The 4-mm radioactive seed was introduced within an 18-gauge needle and guided into the lesion by ultrasonography (Figure 3). Finally, the exact For personal use only. No other uses without permission. position of the seed was confirmed with a portable gamma camera fitted with adequate I-125 photopeak energy (Figure 4a and 4b).

Dissection by layers was guided by the gamma probe until the I-125 seed was reached. Once localized, excision of the fibrotic nodule was performed by dissecting the tissue 1.5 cm around the radioactive seed. Hemostasis was achieved without complications. Fascia was sutured with 2-0 polyglactin 910, and subcutaneous layer with 3-0 polyglactin 910. The radioactive seed was confirmed to be placed in the center of the excised nodule and a detailed visual inspection of the piece to check the excision margins were free of endometriosis was done. Radioactive seed localization and excision surgery were performed during the same day. The patient had a good postoperative course and was discharged the same day of the intervention. Endometriosis was confirmed in the histopathological exam and the margins of the excised nodule were free of endometriotic tissue. -At the three months follow-up visit,

the patient was actively looking for pregnancy and reported not pain during the two postoperative menses.

Discussion

Here we report a case where RSL was successfully used to localize and excise a nonpalpable extrapelvic endometriotic lesion. To our knowledge, this is the first time that RSL has been used in a patient with endometriosis.

Endometriotic lesions in the abdominal wall and the inguinal area are rare and commonly misdiagnosed [1,4]. Inguinal endometriosis is defined as the presence of endometriotic tissue in the inguinal area, which includes the inguinal canal, the extraperitoneal portion of the round ligament, the inguinal lymph nodes, and the subcutaneous adipose tissue [1]. In abdominal endometriosis, lesions grow in the muscle or the subcutaneous adipose tissue of the abdominal wall [1], These types of For personal use only No other uses without permission. It is in the property of the subcutaneous adipose tissue of the abdominal wall [1], These types of For personal use only No other uses without permission. It is in the property of the prope

Our patient presented with a non-palpable endometriotic lesion in the abdominal wall. Moreover, contraceptive discontinuation was not possible due to previously reported pain recurrence after treatment interruption, which kept the endometriotic nodule small and non-palpable. As most of the local techniques are still under study [10], we decided to use RSL to guide excision of the lesion. We maintained contraceptive treatment up to its removal to manage associated pain. We believe that with the use of RSL we were minimizing the risk of a wide excision, and its subsequent subcutaneous

defect, as the nodule was perfectly localized and the surgical excision could be accurate.

There are different methods available to accurately locate non-palpable lesions, including RSL, wire-guided localization (WGL), and radioguided occult lesion localization (ROLL), but their use for the treatment of endometriosis is rare. As far as we know, only two studies using WGL in scar and pulmonary endometriosis [5,6], and one study using ROLL for the excision of an endometriotic lesion in the abdominal wall, have been described [7].

Studies comparing WGL, RSL and ROLL in breast surgery show similar results for all methods in the successful excision of non-palpable lesions [2]; however, ROLL and RSL are sometimes favored over WGL because they facilitate a better access to the lesion and minimize patient inconvenience. RSL is a precise technique as the pownloaded for Anonymous User (n/a) at Dokuz Eylül University For personal use only. No other uses without permission. radioactive marker is encapsulated and migration of the radioactive seed is minimal [8].

In our study, RSL allowed the rapid detection and complete excision of the endometriotic lesion in the abdominal wall. Similarly, Vitral et al. report the rapid surgical identification and ability to have complete excision of the lesion with ROLL [7]. Complete removal of endometriotic lesions is important to reduce recurrence and reoperation rates. In this sense, a recent systematic review and meta-analysis showed better margin negativity and reduced reoperation rate of RSL vs. WGL for the removal of non-palpable breast lesions [3]. In our case, we suggest that the clean margins achieved by using RSL for the excision of the endometriotic lesion would translate in a reduction of recurrence and better prognosis for our patient.

RSL has been extensively used in breast surgery, and it has been recently proposed as a suitable technique for preoperative localization of other lesions, such as non-palpable lymph-nodes[9]. Our experience adds preoperative localization of non-palpable endometriotic lesions to the list of potential applications for RSL.

Lastly, a disadvantage of RSL is that it uses a radioactive agent. However, the radioactive energy of the I-125 seed is low, and RSL has been extensively shown to be a safe procedure. Therefore, we propose RSL as an accurate and feasible technique for the removal of non-palpable endometriotic lesions.

Conclusion

We have used RSL to locate and remove an endometriotic lesion in the abdominal wall for, as far as we know, the first time. The use of RSL allowed the rapid detection and complete excision of the small, non-palpable endometriotic nodule.

Disclosures

The authors declare that they have no conflict of interest and nothing to disclose.

Downloaded for Anonymous User (n/a) at Dokuz Eylül University For personal use only. No other uses without permission.

References

- Chamié Luciana P., Ribeiro Duarte Miguel Ferreira Rodrigues, Tiferes Dario A.,
 Macedo Neto Augusto Cesar de, Serafini Paulo C. Atypical Sites of Deeply
 Infiltrative Endometriosis: Clinical Characteristics and Imaging Findings.

 RadioGraphics. 2018;38(1):309–28. Doi: 10.1148/rg.2018170093.
- 2 Chan Benjamin K.Y., Wiseberg-Firtell Jill A., Jois Ramesh H.S., Jensen Katrin, Audisio Riccardo A. Localization techniques for guided surgical excision of non-palpable breast lesions. *Cochrane Database Syst Rev.* 2015. Doi: 10.1002/14651858.CD009206.pub2.
- Wang Gui Lin, Tsikouras Panagiotis, Zuo Huai Quan, et al. Radioactive seed localization and wire guided localization in breast cancer: A systematic review and meta-analysis. *J BUON*. 2019;24(1):48–60.

 Downloaded for Anonymous User (n/a) at Dokuz Eylül University For personal use only. No other uses without permission.
- 4 Lopez Carrasco Ana, Hernandez Gutierrez Alicia, Hidalgo Gutierrez Paula Alegria, et al. Sciatic nerve involvement as an unusual presentation of deep endometriosis. *J Endometr PELVIC PAIN Disord*. 2017. Doi: 10.5301/jeppd.5000232.
- Chao Yin Kai, Ko Po Jen, Yeow Kee Min, Liu Yun Hen. Video-assisted thoracoscopic surgery for catamenial hemoptysis: The rationale of preoperative computed tomography-guided hook-wire localization. *Surg Laparosc Endosc Percutaneous Tech.* 2006. Doi: 10.1097/01.sle.0000213729.57462.c7.
- 6 Hull ML, Gun MT, Ritossa M. Hook-wire insertion facilitates the excision of scar endometriosis. *BJOG An Int J Obstet Gynaecol.* 2006. Doi: 10.1111/j.1471-0528.2006.00941.x.
- 7 Vitral Geraldo Sérgio Farinazzo, Salgado Hakayna Calegaro, Rangel João Matheus de Castro. Use of radioguided surgery in abdominal wall

- endometriosis: An innovative approach. *World J Nucl Med.* 2018. Doi: 10.4103/wjnm.wjnm_47_17.
- Alderliesten Tanja, Loo Claudette E., Pengel Kenneth E., Rutgers Emiel J Th, Gilhuijs Kenneth G A, Vrancken Peeters Marie Jeanne T F D. Radioactive seed localization of breast lesions: An adequate localization method without seed migration. Breast J. 2011;17(6):594–601. Doi: 10.1111/j.1524-4741.2011.01155.x.
- 9 Hassing C. M.S., Tvedskov T. F., Kroman N., et al. Radioactive seed localisation of non-palpable lymph nodes A feasibility study. *Eur J Surg Oncol*. 2018;44(5):725–30. Doi: 10.1016/j.ejso.2018.02.211.
- 10. Maillot, J., Brun, J. L., Dubuisson, V., Bazot, M., Grenier, N., & Cornelis, F. H.

 Mid-term outcomes after percutaneous cryoablation of symptomatic pabdomina No other uses without permission.

 wall endometriosis: comparison with surgery alone in a single institution. Eur

 Radiol. 2017 Oct;27(10):4298-4306. doi: 10.1007/s00330-017-4827-7.

Figure legends

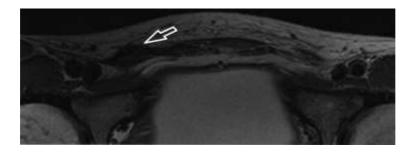

Figure 1

Axial T2 weighted MR image. An ill-defined hypointense nodule of 11 mm in the right suprapubic abdominal wall, between the insertion of the abdominal oblique and anterior rectus abdominis muscles, adjacent to the groin.

Downloaded for Anonymous User (n/a) at Dokuz Eylül University For personal use only. No other uses without permission.

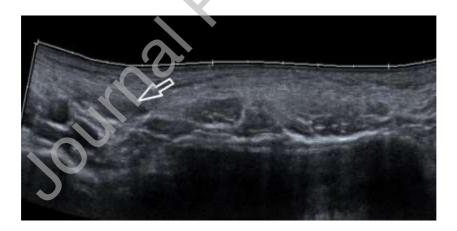

Figure 2

Corresponding ultrasound image of the abdominal wall where the hypoechogenic nodule (arrow) is identified

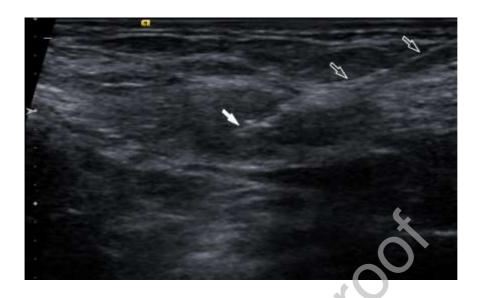

Figure 3

Downloaded for Anonymous User (n/a) at Dokuz Eylül University For personal use only. No other uses without permission.

The radioactive seed was introduced within an 18-gauge needle, and placed guided by ultrasonography into the lesion.





Figure 4a and 4b

The exact position of the seed was confirmed with a portable gamma camera fitted with adequate iodine-125 photopeak energy.

Downloaded for Anonymous User (n/a) at Dokuz Eylül University For personal use only. No other uses without permission.